





SOME TOXICOLOGICAL STUDIES ON EFFECT OF SOME WATER POLLUTANTS (HEAVY METALS) IN ALBINO RATS

Samar S. Ibrahim, Bakery H.H., El-shawarby R.M., Abuo Salem M.E. and Nabila, M.A. Department of Forensic Medicine & Toxicology. Faculty of Vet. Med. Benha University

ABSTRACT

The toxicological studies of cadmium (Cd), lead (Pb) and manganese (Mn), were carried out on albino rat. Twenty five rat classified to five equal groups. First group was given water contain Cd, Pb and Mn, as (0.54g/L,0.73g L 0.54g/L)respectively and kept as positive control. Second, third and forth groups were given water (orally by stomach tube 1ml/rat/day for 2 month) contain some pollutant as first group but after treatment with alum, ferric chloride and *Pseudomonas* bacteria respectively. Fifth group administrated distal water and kept as control negative. At the end of experiment serum sample were collected for estimation of Alanine amino transferase (ALT), Aspatrate amino transferase (AST) and electrolytes (Na, Ca, Ph and K), liver samples collected for determination of oxidative cascade and samples from liver and kidney were collected for residues and histopathological examination. The result indicated that the forth group (given water treated with *Pseudomonas* bacteria) showed less toxic effect than other groups (second and third) in which water was treated by alum and ferric chloride respectively. We can concluded that removal of heavy metal from water by bacteria was more effective than removal by ferric chloride which was more effective than removal by alum.

Key words: Heavy metal, oxidative stress, residues

BVMJ-27(1):49-61, 2014)

1. INTRODUCTION

nvironmental pollution is one of the major problems of the world and it is increasing day by day due to urbanization and industrialization (Mustafa et al 2010). Water used in industries creates a waste that has potential hazards for our environment due to the introduction of various contaminants such as heavy metal (Prabavathy and De 2010). These pollutants find their way to aquatic ecosystem such as river, ponds and lakes which cause risk to the health of human and ecosystem (Rehman Anjum and Reddy 2013). Heavy metals are relatively low concentration toxic at (Raymond and Felix 2011). Heavy metals exert their toxic effect by generating reactive oxygen species (ROS) such as O²⁻, H₂O₂, and .OH causing oxidative stress(Shaista et al., 2010, Chezhian et al., 2011, Mehmet et al., 2011). Foyer and Noctor 2002 reported that

reactive oxygen species will affect the regular metabolism by damaging the cellular components. Lead can cause adverse effect on heart, brain, kidney, reproductive tract and also cause chromosomal abnormalities (Hao et al., 2002) also cadmium cause poisoning in various tissues (liver, kidney and testes) of humans and animals (Stohs et al., 2000) while Lu et al., 2005 reported that although manganese has less poisoning effects on human comparing with other metals but chronic entering to body more than usual amount has pathologic effect called Magnesia. Cadmium, lead and manganese have the ability to induce and synergize significant imbalance in plasma electrolytes in mice in a short period of time and therefore can be used as biomarker of heavy metal pollution as well as deterioration (Osuala et al 2013). For all the above many

trails were performed for treatment of water such trails polluted include bioremediation and coagulation with aluminum or iron salts. In bioremediation a biological agents, mainly microorganisms, e.g. yeast, fungi or bacteria to clean up contaminated soil and water (Strong and Burgess, 2008). Coagulation is one of the most important physicochemical operations used in water treatment (Pernitsky and The most 2006). common coagulation process is by alum while coagulation with iron salt produce good result when conditions are too acidic and give chemical sludge that difficult to removed (Tripathy and De 2006). This study aimed to investigate the toxic effect of heavy metals (in polluted water before and after treatment) on rats through, detect the residues of heavy metal in liver and kidneys , determine liver oxidative cascade (GSH, **GST** MDA), analysis electrolytes(Ca, Na, Ph and K) and serum level of ALT and AST activity.

2. MATERIAL AND METHOD

2.1 Experimental animals.

Twenty five apparently healthy albino rats were obtained from Veterinary Serum And Vaccine Research Institute, Abbasia, Cairo, Egypt. The animals housed in stainless steel wire bottom cages and kept under constant environmental conditions and fed on fresh standard pellet and given tap water ad libitum throughout the study. All animals were acclimatized for 1 week before the beginning of the experiment.

2.2 Experimental design.

In this study twenty five albino rats were divided in to five groups each one five rats. First Group administrated water polluted with cadmium (0.54g cadmium sulphate /1L distal water), lead (0.73g lead acetate /1L distal water) and manganese (0.54g manganese sulphate / 1Ldistal water) and kept as positive

control. Second Group administrated water after treatment with conventional method bv Alum. Third Group administrated water after treatment with chemical method by ferric chloride. Forth Group administrated water after treatment with bioremediation Pseudomonas bacteria. Fifth Group administrated distal water and kept as negative control. 1ml water daily / rat, orally by stomach tube for 2 months, kept under observation all over the experimental period.

2.3 Detection of trace element residue in liver and kidney.

Determinations of trace element were performed according to (Al Ghais 1995).

2.4 Detection of liver oxidative stress parameters.

Determination of GSH, GST and MDA in liver tissue homogenate were performed according to (Beutler E., et al 1963; Habig *et al.*, 1974 and Satoh K., 1978) respectively.

2.5 Biochemical analysis.

ALT and AST in serum samples according to (Schumann and Klauke 2003) while Potassium ,Phosphorous, Sodium and Calcium levels in serum samples were detected according to (Sunderman and Sunderman, 1985, El-Merzabani et al., 1977, Trinder, 1951 and Grindler and King, 1972) respectively .

2.6 Histopathological examination.

Autopsy samples were taken from liver and kidney in different group of rat for histopathological examinations according to Banchroft et al, 1996.

2.7 Statistical analysis.

The data were analyzed for obtaining mean, standard deviation (SD) and statistical comparisons between means of different groups. The statistical analyses were done by one way ANOVA and DUNCAN test using SPSS program version 16. (Kirk 1982). *P* value < 0.05 was assumed for statistical significance.

3. RESULT

3.1 Heavy metal residues in liver and kidney.

Table (1) illustrated that Regarding cadmium residue in liver and kidney of rats in control positive group first group significant increase compared with control negative group fifth group while after water treatment it was significant increased in second and third group however in between 3 groups of treatment there were significant increase in second and third group in compared with forth group. Lead and manganese residue in liver and kidney of rats in control positive group showed significant increase in compared with control negative group while after water treatment there were significant increase in second, third and forth group in compared with control negative group and in compared in between.

3.2 Liver oxidative stress parameters.

Concerning to level of GSH highly decreased significant in control positive group (first group) comparison to control negative group (fifth group). Second and third group showed significant decrease in GSH when compared with control negative group, while forth group cleared no significant decreased in compared with control negative group. Concerning to level of GST and MDA were significant increased in control positive group (first group) were recorded in comparison to control negative group groups (second and (fifth group). third)taken water after treatment by Alum and ferric chloride there were

significant increase in GST and MDA when compared with control negative group, while after treatment of water by pseudomonas bacteria there were no significant increase in compared with control negative group as cleared in table (2).

3.3 Biochemical analysis.

3.3.1 ALT and AST level: Concerning to ALT level significant increase in control positive group (first group) in comparison to control negative group (fifth group). groups given water after Alum treatment by and chloride(second and third) there were significant increase when compared with control negative group, while given water treated group bioremediation(forth group) there were no significant increase in compared with control negative group. Concerning to AST level significant increase in control positive group was observed. After treatment of water by Alum and ferric chloride there were significant increase recorded in second and third group when compared with control negative group, while after of treatment water by bioremediation(forth group) there were no significant increase in compared with control negative group as showed in table (3).

3.3.2 Electrolytes levels in serum .Regarding to the effect of heavy metal on the mineral (calcium, phosphorous, sodium and potassium) there were significant increase at groups first, second, third and forth in comparison to control negative group (fifth group) as clear in table (4)

3.4 Histopathological examination.

Concerning to histopathological finding on liver and kidney. Liver first group showed focal inflammatory cells aggregation was detected in the portal

Table (1). Residue of polluted surface water before and after treatment on liver and kidney of albino rats.

Item	WHO/	Group I	Group II	Group III	Group IV	Group V
	FAO 2007	Control	P.S.W.	P.S.W	P.S.W.	Control
	mg/kg	positive	treated	treated	treated	Negativ
			Alum	Ferric	Bioremed	e
				chloride	iation	
Cd Liver		0.556	0.151±	$0.068 \pm$	0.027	0.001±
		$\pm 0.01^{a}$	0.009^{b}	0.015^{c}	$\pm 0.015^{d}$	0.001^{d}
Cd	1	$2.56 \pm$	$1.64 \pm$	1.22	$0.15 \pm$	$0.020\pm$
Kidney		0.19 a	0.07^{-b}	$\pm 0.01^{-c}$	0.04^{d}	0.01^{d}
Pb Liver	0.1-0.5	$0.78 \pm$	$0.18 \pm$	$0.17 \pm$	$0.09 \pm$	$0.046 \pm$
		0.05 a	0.03 ^b	0.02^{b}	0.01^{c}	0.006^{d}
Pb	0.1-0.5	0.71	$0.19 \pm$	$0.11 \pm$	$0.09 \pm$	$0.044 \pm$
Kidney		$\pm~0.05$ a	0.02^{b}	0.01^{c}	0.03 ^c	0.01^{d}
Mn	0.5	$0.577 \pm$	$0.200 \pm$	$0.178 \pm$	$0.088 \pm$	$0.03 \pm$
Liver		0.02 a	$0.02^{\rm b}$	0.106 ^b	0.008^{c}	0.007^{d}
Mn	0.5	$0.55 \pm$	$0.108 \pm$	0.074	$0.042 \pm$	$0.015 \pm$
Kidney		0.008 a	0.013 ^b	±0.01 °	0.003^{c}	0.025 ^d

Mean with different letters at the same raw differ significant (P < 0.05).

Table (2). Effect of polluted surface water before and after treatment on oxidative stress parameters on liver homogenate of albino rats.

Groups	GSH mmol/g. tissue	GST U/ g. tissue	MDA nmol/g. tissue
Group I. (Positive Control)	5.77±	1.5 ±	12.47
P. S.W. wit3h Cd, Pb and Mn	0.81^{c}	0.02^{a}	$\pm 0.74^{a}$
Group II.	$7.91 \pm$	1.29	8.88
P. S.W. treated with Alum	0.22 ^b	$\pm 0.21^{a}$	$\pm 0.46^{\rm b}$
Group III.	$9.67 \pm$	1.14 ±	$8.06 \pm$
P. S.W. treated with ferric chloride	1.19 ^b	0.22^{a}	0.64 ^b
Group IV.	$11.94 \pm$	$1.05 \pm$	7.53
P. S.W. treated with Bioremedation	0.53 a	0.2^{a}	$\pm 1.01^{b}$
Group V. (Negative Control)	$14.08 \pm$	0.84	6.25
Distal water	0.25 a	$\pm 0.21^{b}$	$\pm 0.72^{\rm c}$

Mean with different letters at the same raw differ significant (P < 0.05).

Samar Ibrahim et al (2014)

Table (3). Effect of polluted surface water before and after treatment on ALT & AST level of serum of albino rats.

	ALT	AST
Groups	U/L	U/L
Group I. (Positive Control)	49.98±	90.4 ±
P. S.W. with Cd, Pb and Mn	3.11 ^a	4.7 a
Group II.	$32.6 \pm$	65.7±
P. S.W. treated with Alum	1.50 ^b	3.9 b
Group III.	$20.16 \pm$	53.0±
P. S.W. treated with ferric chloride	4.2 ^c	4.7 °
Group IV.	$17.44 \pm$	48.1±
P. S.W. treated with Bioremediation	2.4 ^d	2.9 ^d
Group V. (Negative Control)	$16.98 \pm$	45.61±
Distal water	5.9 ^d	4.0 e

Mean with different letters at the same raw differ significant (P < 0.05).

Table (4). Effect of polluted surface water before and after treatment on electrolytes level of serum of albino rats.

Mean with different letters at the same raw differ significant (P < 0.05).

	Sodium	Potassi	Calcium	Phosph
Groups	mEq / L	mEq / L	mg/dl	mg/dl
Group I. (Positive Control)	187.20±	15.14±	20.07	19.88 ±
P. S.W. with Cd, Pb and Mn	1.85 ^a	1.72 ^a	$\pm 0.03^{a}$	0.007^{a}
Group II.	$175.02 \pm$	9.50	$15.92 \pm$	$13.78 \pm$
P. S.W. treated with Alum	1.19 ^a	$\pm 0.09^{b}$	0.08^{b}	0.01^{b}
Group III.	$169.99 \pm$	9.58±	$14.72 \pm$	$13.66 \pm$
P. S.W. treated with ferric chloride	0.92^{a}	0.24 ^c	0.07^{c}	0.04^{c}
Group IV.	$160.62 \pm$	8.61	$14.53 \pm$	$12.49 \pm$
P. S.W. treated with Bioremedation	2.1 ^b	± 0.03 d	0.02^{d}	0.02^{d}
Group V. (Negative Control)	$156.68 \pm$	7.58	$13.49 \pm$	$11.40 \pm$
Distal water	0.44^{c}	$\pm 0.11^{d}$	0.01^{e}	0.007^{e}

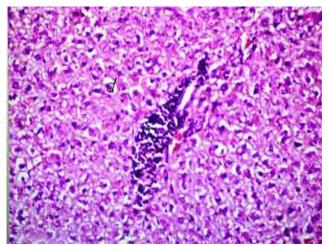

Fig (1). Liver of rat in group I showing degenerative changes in the hepatocytes (d) with inflammatory cells aggregation (m) in portal area. H & E stain x400.

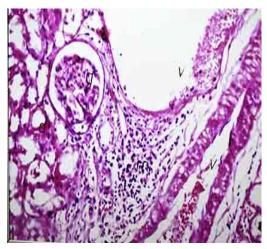

Fig (2). Kidney of rat in group I showing perivascular and periglomerular inflammatory cells infiltration (m) with congestion in blood vessels (v). H & E stain x 400.

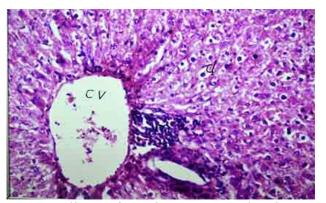

Fig (3). liver of rat in group II showing dilation in portal vein (Pv) with inflammatory cells aggregation in portal areas (m) as well as dilatation in bile duct (bd) and degeneration in hepatocytes (d). H&E stain x 400.

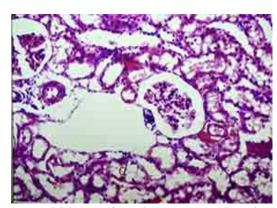

Fig (4) kidney of rat in group II showing degeneration in lining epithelium of the tubules (d) H &E stain x 400

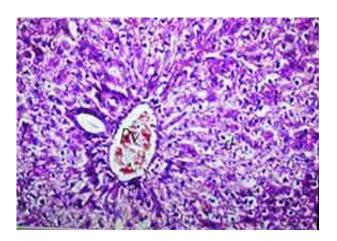

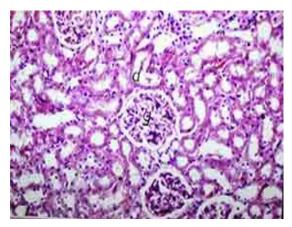

Fig (5). Liver of rat in group III showing congestion in portal vein (pv) with degeneration in the hepatocytes (d). H & E stain \times 400.

Fig (6). Kidney of rat in group III showing mild congestion in glomerular tuft (g). H & E stain x 400.

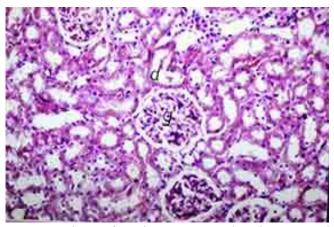

Fig (7). Liver of rat in group IV showing normal histological structure. H & E stain x 400

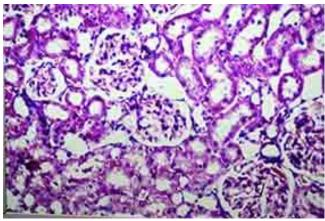

Fig (8) kidney of rat in group IV showing mild congestion in glomerular tuft (g) H & E stain x 400.

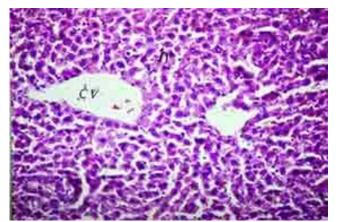

Fig 9. Liver of rat in group V showing n normal histological structure of the central vein (CV) and surrounding hepatocytes (h) H&E stain x 400.

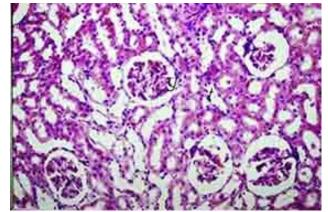

Fig 10. Kidney of rat in group V showing normal histological structure of the glomeruli (g) and tubules (t) of the cortex .H & E stain x 400.

with degenerative area associated hepatocytes. change in the The portal areas showed sever congestion in the portal vein as well as dilatation in the bile ducts (Fig.1). Kidney showed inflammatory cells infiltration was observed in the perivascular and in the periglomerular tissues, as well as in between the degenerated and necrosis tubules at the cortex. The corticomedullary portion showed degenerative change in the tubules Liver of second (Fig.2). showed inflammatory cells aggregation in portal area as well as dilatation in the portal veins and bile ducts (Fig.3). While kidney showed degeneration in the lining epithelium of the tubules (Fig.4). Liver of third group showed congestion in the portal vein associated with degeneration in the heopatocytes (Fig.5). kidney showed mild congestion in glomerular tufts (Fig.6).Liver the group showed of forth histopathological alterations (Fig.7). While kidney showed mild congestion noticed was glomerular tufts (Fig.8). All these results in comparison to control negative group as clear in (Fig 9&10).

4. DISCUSSION

Results of Heavy metal residues in liver and kidney before water treatment were similar to (Bala et al 2012 and Bala et 2013) who also reported concentration of lead in liver than in kidney which may be as a result of detoxification of toxic substance by the liver, while concentration found in kidney may be as a result of excretory function of the kidney, in which some toxic substance are mobilized from the body tissues and are send to the kidney for excretion. This result was in line with those reported by (Doyle

Spaulding 1978 and Stabel-Tancher et al 1975). Highest level of cadmium which found in kidney samples and more than in the liver are agreed with (Gasparik et al., 2004). The higher concentration cadmium in the kidney tissue is due to detoxification function of the organ where these metals accumulated (Stoyke et al., 1995). Animals exposed to cadmium accumulate it in their livers and kidneys as their free protein thiol group content which leads to strong fixation of heavy metals. The concentration of manganese in the liver is significantly higher than that of kidneys. Our results are in line with (Razavian and Rabiee 2014). Concentration of manganese in liver was higher than that of kidney may be due to Mn is repelled by faces, urine, milk and sweat, but the main place to filtrate Mn is the liver (99%) so that higher concentration of manganese makes some disorders on fatty acids elongation and saturation in the liver (Senturk and Oner 1996). Our results supported histopathological changes on liver (Fig. 1).

Our result of Liver oxidative stress parameters in group taken water before treatment was agreed with (El-Sayed 2008) which may be due to heavy metal induced oxidative damage by increased lipid peroxidation and inhibitions of enzymes required to prevent such oxidative damage. Similar results showed by (Kelley et al., 1999). The damages caused by heavy metal were clear in the histological examination in the form of vacuolar, hydropic as well as fatty changes of the hepatocytes, renal tubular and testicular cells that finally showed sloughed. These results were coincide with those reported by many investigators (Gunn et al., 1963, Gibbiani, 1966, WHO, 1992, Karl et al., 2005). A possible explanations for heavy metal induced damage via production of free radicals that alter mitochondrial activity and genetic information. The cellular damage showed in liver, kidneys and testes in the present study results from cadmium binding to SH –group in tissues, the production of lipid peroxides and the depletion of the

glutathione besides inhibition of the activity of antioxidant enzymes (Sarkar et al., 1995). The another explanation is that heavy metal detoxified in the liver through formation of metallothionein complex, which is slowly released from that organ causing congestion, hemorrhage, apoptosis and necrosis (Brazoska et al., 2003). Finally, the renal damaged in the present study may be due to that heavy metal induced impairment to the glomerular infiltrations in rats causing renal tubular degeneration, necrosis and fibrosis (Uriu et al., 1998).this result confirmed with the histopathological change in fig (1) as there were Focal inflammatory cells aggregation was detected in the portal area associated with degenerative change in the hepatocytes (fatty change and vacuolar degeneration) in liver and there were Focal inflammatory cells infiltration was observed in the perivascular and in the periglomerular tissues as well as in between the degenerated and necrosis tubules at the cortex. The corticomedullary portion showed degenerative change in the tubules (Fig 2) in kidney.

Our result of ALT and AST before treatment similar to result obtained by (Nabil, et al 2012 and Shi and Mao 1994). The significant increase on ALT and AST activities throughout the experimental period is directly related to progressive liver damage and necrosis leading to liberation of these enzymes or due to extensive break down of body tissue (George et al 1963). Furthermore may be due to free radicals generating during thiol autoxidation (Thiol and oxygen radicals) may be the primary sources of oxidants that may contribute to the heavy metals induced high liver microsomal membrane fluidity, free radical generation and alteration in the liver tissue histogram (Abdou, et al 2007). Our results supported by histopathological changes on liver fig (1).

Our result of electrolytes level in serum before treatment agreed with result obtained by (Sheikh et al 2011). This result may be due to trace elements cause

alteration on channel properties it has been showed that membrane proteins including ion channels are responsive to redox state (Bertl and Slayman 1990). Changes in the redox state of amino acid residues in channel proteins may lead conformational change and alterations of channel activity (Ruppersberg et al 1991). that may contributed by heavy metal have the ability to induce and synergise significant imbalance in plasma electrolyte in mice in short period of time and therefore can be used as a biomarker of heavy metal pollution as well as as early warning signal of cell deterioration (Osuala, et al 2013). Our result confirmed by histopathological finding on liver and kidney of treated groups our result agreed with Vinoth Kumar et al 2010

Our result after polluted water treatment may be attributed to treatment by bioremediation occurred as the bacterial cell wall is the first component that comes into contact with metal ions where the solutes can be deposited on the surface or within the cell wall structure. Since the mode of solute uptake by dead/inactive extracellular, the cells chemical functional groups of the cell wall play vital roles in biosorption (Doyle et al., 1980). Treatment by Alum and Ferric chloride occurred as they form coagulant with heavy metal that can be easily removed (Citulski et al 2009).

5. REFERENCES

Abdou, Z.A., Attia, M.H., Raafat, M.A. 2007. Protective effect of citric acid and thiol compounds against cadmium and lead toxicity in experimental animals. J. Biol. Chem. Environ. Sci. 2(2): 481-497.

Al- Ghais, S. M. 1995. Heavy metal concentrations in the tissue of Sparus Serba from the United Arab Emirates. Contam. Toxicol. 55:581.

Bala, A., Junaidu, A.U., Salihu, M.D., Onifade, K.I., Magaji, A. A., Faleke, O.O., Saulawa, M.A., Musawa, A.I.,

- Mohammed, M., Muhammad, L.U., Pewan, S.B., Anzaku, S.A., Emenna P. 2012. Survey of Lead (Pb) Residue in Kidney and Liver of Slaughtered Cattle in Sokoto Central Abattoir, Sokoto State, Nigeria. J. Vet. Adv. 2(3): 132-138
- Bala, A., Muhammad, L.U., Pewan, S.B., Ahmed, M.S., Muhammad, M., Junaidu, A.U., Salihu, M.D., Magaji, A.A., Faleke, O.O., Agaie, B.M., Anzaku, S.A., Saulawa, M.A. 2013. Determination of lead (Pb) residue in kidney, liver and muscle of slaughtered cattle in Jos Central Abattoir, Plateau State, Nigeria. J. of Environ. Sci. Toxicology and Food Technology (ISOR- JESTFT) 7(6): 48-51.
- Banchroft, J. D., Stevens, A., Turner, D. R. 1996. Theory and practice of Histological Techniques. 4th ed. Churchill Livingstone, New York, London, San Francisco, Tokyo.
- Bertl, A., Slayman, C.L. 1990. Cationseletive channels in the vacular membrane of saccharomyces. Dependence on calcium, redox state, and voltage. Proc. Nat. Acad. Sci. USA 87: 7824 – 7828.
- Beutler, E., Duron O., Kelly, M.B. 1963. J. Lab. Clin. Med., 61: 882.
- Brazoska, M.M., Moniuszka, J.J., Sawick, B. 2003. "Liver and kidney function and histology in rats exposed to cadmium and ethanol." Alcohol and Alcoholism, 38: 1-10.
- Chezhian, A., Kabilan, N., Suresh, K., Senthamil, S. 2011. Influence of different calcium levels and low ph of water on the plasma electrolyte regulation of a fresh water teleost fish cyprinus carpio var. communies, (Linnaeus, 1958). Curr. Res. J. Biol. Sci. 3(2):147-154.
- Citulski, J., khosrow, F., Kent, F. 2009. Optimization of phosphorus removal in secondary effluent using immersed ultrafiltration membranes with in line coagulant pretreatment- implications for advanced water treatment and reuse

- applications. Journal of Environmental Engineering and Science 36:1272-1283.
- Doyle, J.J., Spaulding, J.E. 1978. Toxic and essential trace elements in meat. a review. Journal of Animal Science 47:389-419.
- Doyle, R.J., Matthews, T.H., Streips, U.N. 1980. "Chemical basis for selectivity of metal ions by the *Bacillus subtilis* cell wall", J. Bacteriol. 143. 471–480.
- El-Merzabani. M. M., El- Aaser, A. A., Zakhary, N. I. 1977. J. Clin. Biochem. 15 .715-718.
- El-sayed, E.M. 2008. Pathological and clinic-pathological studies on the protective effect of vitamin E against cadmium chloride toxicosis in male albino rat. Egypt. J. Copm. Path. & Clinic. Path. 21(3): 32-52.
- FAO/WHO. 2007. Report of the 32nd Session of the codex committee of the food additives Contaminants. Beijing People's Republic of China, 20-24 March.
- Foyer, C.H., Noctor, G. 2002. Oxygen processing in photosynthesis: regulation and signaling. New Phytol 146: 359-388.
- Gasparik, J., Massanyi, P., Slamecka, J., Fabis, M., Jurcik, R. 2004. Concentration of selected metals in liver, kidney and muscles of the Red Deer (Cervus elaphus). J. Environ. Sci. Health A 39: 2105-2111.
- George, J.K., Davi, D.A., Lucile, N.V. 1963. Aortic Aeromedical lab oratorye AP 0731, Seatle, Washington, Same metabolic effects of methionine toxicity in the rat. J. Nutr. 80. 63.
- Gibbiani, G. 1966. "Action of cadmium chloride on sensory ganglia." Experientia, 22: 386-399
- Grindler, M., King, J. D 1972. . Am. J. Clin. Path. 58: 376.
- Gunn, S.A., Gould, T.C., Anderson, W.A. 1963. Cadmium induced interstitial cell tumors in rats and mice and their revention by zinc." J. Nath. Cancer Inst., 31. 745-759

- Habig, W., Pabst, M. W. 1974. J. Biol. Chem. 249: 7130-7139.
- Hao, S., Tian, P., Tang, W., Ru, B. 2002. Protective effect extra metallothioneins from rabbit liver induced by zinc on toxicity of lead in rat primary hepatocyte culture. Wei Sheng Yan Jiu, 31:229-231.
- Karl, E., Mason, J.A., Robert, R., Nesbit, O. 2005. cadmium-induced injury of the rat testes. The Anatomical Record, 149(1): 135-147.
- Kelley, C., Sargent, D.E., Uno, J.K. 1999. "Cadmium therapeutic agents." Curr. Pharm. Des., 5: 229-240.
- Kirk, J. 1982. Experimental design. procedures for the behavioral sciences, 2nd edition Brooks/ cole publishing, Monterey, California. 3: 176-178.
- Lu, L., Zhang, L. L , Li, G. J. 2005. Alteration of serum concentrations of manganese, iron, ferritin, and transferrin receptor following exposure to welding fumes among career welders. Neurotoxicology. 26(2): 257-265.
- Mehmet, B.E., Sibel, A., Kubra, K. 2011. Alteration in the Hematological and Biochemical parameters and Plasma Ion Concentrations of Common Carp, (*Caprinus carpio* L., 1758) After Short Term Exposure to Sublethal Concentrations of Lead. Kafkas Univ. Vet. Fak. Derg. 20(10): 30.
- Mustafa, S., Ahmad, T., Naum, A., Shah, K.H., Wassum, M. 2010. Kinetics of chromium ion removal from tannery wastes using Amberliti IRA 400c and its hybrids, Water, Air and Soil pollution, 210(1-4): 43-50.
- Nabil, M.I., Eweis, E.A., El-Beltagi, H.S., Abdel- Mobdy, Y.E., 2012. effect of lead acetat toxicity on expermintal male albino rat. Asian Pac. J. Trop. Biomed 2(1): 41-46.
- Osuala, F.I., Otitoloju, A.A., Igwo-Ezikpe, M.N. 2013. Sublethal effects of cadmium, manganese, lead, zinc and iron on the plasma electrolytes regulation of mice, Mus Musculus.

- Afr.J. Environ. Sci. Technol.7 (9): 925-931.
- Prabavathy, C., De, S. 2010. Modelity and transport parameters during nanofilteration of degreasing effluent from a tannery, Asia-pacific Journal of Chemical Engineering, 5: 72 82.
- Raymond, A.W., Felix, E.O. 2011. Heavy metals in contaminated soils. a review of sources, chemistry, risks and best available strategies for remediation. ISRN Ecol. 1-20.
- Razavian, S.M., Rabie, M. 2014. Evaluation of liver biochemical parameters in manganese miners. Zahedan J Res Med Sci (ZJRMS), 16(6): 64-67.
- Reshma Anjum, M., Reddy. S. 2013. Effect of perinatal exposure to lead acetate on testicular lipid peroxidation in adult rats. Int. J. Pharm. Bio. Sci. 4(1): (B) 893-898.
- Ruppersberg, J.P., Stocker, M., Pongs, O., Heinemann, S.H., Frank, R., Koenen, M. 1991. Regulation of fast inactivation of cloned mammalian Ik (A) channels by cyteine oxidation. Nature 352: 711-714.
- Sarkar, S., Yada V.P., Trivedi, R. Bhatngar, D. (1995). "Cadmium induced lipid peroxidation and the status of the antioxidant system in rat tissues. J Trace Elem Med Biol., 9(3).144-9.
- Satoh, K. 1978. Clinica Chimica Acta 90: 37.
- Schumann, G. , Klauke, R. 2003 . Clin. Chim. Acta.327: 69-79
- Senturk, U.K., Oner, G. 1996. The effect of manganese induced hypercholesterolemia on learning in rats. Biol. Trace Elem. Res. 51(3): 249-257.
- Shaista, N., Saeed, A.N., Yasar, S., Armit, P. 2010. Determination of heavy metals in fresh water fish species of the river ravi, pakistan compared to farmed fish varieties. Environ. Monit. Assess. 167(1-4): 461-471.
- Sheikh, T.J., Patel, B.J., Joshi, D.V. 2011. Electrolyte alteration in plasma and

- urine after 28days repeated oral dose toxicity of mercuric chloride in wister rats. J.Appl. Pharma. Sci. 1(10): 150-153.
- Shi, X., Mao, Y. 1994. 8-hydroxy-2-deoxyguanosine formation and DNA damage induced by sulfur trioxide anion radicals. Biochem. Biophys. Res. Commun. 205. 141-147.
- Stable-Tancher. R., Nurmi, E., Karppanen, E. 1975. Content of copper, zinc, lead, cadmium amf mercury in muscle, liver anf kidney of Finnish cattle. Journal. of Science and Agricultural. Soc. 47: 469.
- Stohs, S. J., Bagchi, D. H., Bagchi, M. E. 2000. Oxidative mechanism in the toxicity of chromium and cadmium ions. J. Environ. Pathol. Oncol., 19:201-213.
- Stoyke, E., Doberschutz, K.D., Lusky, K. 1995. Heavy metal contents (cadmium, lead, and mercury) in selected feed stuff, organs and tissue in cattle found different sites of Brandenburg. Mengen. Spureneler. Arbeitstag 15: 269-276.

- Strong, P. J., Burgess, J. E. 2008. Treatment methods for wine related ad distillery wastewaters: a review. *Bioremediation Journal* 12: 70-87.
- Sunderman. F. W. Jr., Sunderman F. W. 1985. Am. J. Clin. Pathol. 29: 95.
- Trinder, P. 1951. Analyst, 76:596.
- Tripathy, T., De, B. R. 2006. flocculation: A new Way to treat the waste water, Journal of Physical Sciences 10: 93-127
- Uriu, K., Kaizu, K., Komine, N., Matsuoka, A.E. 1998. Renal hemodynamic in rats with cadmium induced nephropathology. Toxicol. Appl. Pharmacol. 150: 76-85.
- Vinoth Kumar, P., Amala Pricy, A., Sudheer Kumar, Ch, Kiran Kumar Goud, G. 2010. Hepatoprotective effect of green tea (Camellia sinesis) on cadmium chloride induced toxicity in rats. J. Chem. Pharm. Res., 2(6):125-128.
- WHO 1992. Cadmium. Environmental Health. Criteria 134. Geneva.







بعض الدراسات السمية على تأثير بعض ملوثات المياه (المعادن الثقيلة) على الفئران البيضاء سمر صابر ابراهيم وحاتم حسين بكري ورجب محمود الشورابي ومحمد السيد أبو سالم ونبيلة محمود عبد العليم قسم الطب الشرعي والسموم – كلية الطب البيطري بمشتهر جامعه بنها – القليوبية –مصر

الملخص العربى

اجريت الدراسة لمعرفة التأثير السمى للكادميوم والرصاص والمنجنيز على الفئران البيضاء. تم تقسيم خمس وعشرون فأر على خمس مجموعات يعنى كل مجموعة بها خمسة فئران. المجموعة الأولى. تم اعطائها مياه تحتوي على عنصر الكادميوم والرصاص والمنجنيز بالكميات التالية 0.54 جم/ لتر من الكادميوم و0.54 جم/ لتر من المنجنيز و0.74 جم/ لتر من الرصاص. المجموعة الثانية. تم اعطائها مياه تحتوي على عنصر الكادميوم والرصاص والمنجنيز معالجة بالشبة المجموعة الثالثة تم اعطائها مياه تحتوي على عنصر الكادميوم والرصاص والمنجنيز معالجة بكلوريد الحديديك. المجموعة الرابعة. تم اعطائها مياه تحتوي على عنصر الكادميوم والرصاص والمنجنيز معالجة ببكتيريا السيدومونس. المجموعة الخامسة. تم اعطائها مياه مقطر فقط. استمرت التجربة لمدة شهرين وتم أخذ عينات بعد الذبح بعد الشهرين. تم اخذ السيرم لقياس انزيمات الكبد وهي الألانــين امينــو تــرانس فيــرز والاســبرتيت امينــو تــرانس فيــرز ولقيــاس الالكتروليــت ايضــا مثــل الصــوديوم و البوتاسيوم و الفوسفور و الكالسيوم. تم اخذ الكبد والكلي لقياس المتبقيات من المعادن فيهم وايضا لعمل الفحص الهيسوباتولوجي تم اخذ الكبد ايضا لقياس مضادات الأكسدة وتشمل الجلوت اثيون المخترل والجلوت اثيون اس تـرانس فيـرزو المالونالدهيـدوأظهرت النتـائج انــه عنــد قيـاس وظـائف الكبــد أنزيمـات الألانــين امينــو تــرانس فيـرز والاسبرتيت امينو ترانس فيرز حيث أظهرت النتائج زيادة معنوية في نشاط هذه الانزيمات خلال فترة التجربة. وجد عند قياس الالكتروليت ان نسبة الصوديوم والبوتاسيوم والفوسفور والكالسيوم تزيد زيادة معنويه في المجموعة الاولي وتقل في المجموعات المعالجة حت تصل في المجموعة الرابعة الى نسب تكاد تشابه هذه النسب للمجموعه الخامسة او المجموعة الضابطة. وجد عند قياس مضادات الأكسدة في كبد الفئران التي تضمنت قياس الجلوت اثيون المختزل والجلوت اثيون اس ترانس فيرز حيث اوضحت النتائج انخفاضا معنويا في المجموعات التي تم اعطائها المياه المعالج بينما اظهر قياس المالونداي الداهيد ارتفاعا معنويا في ذلك المجموعات مقارنة بالمجموعة الضابطة الفحص الهستوباثولوجي اسفر عن ان الكبد في المجموعة يحتوي على تغيرات فسادية لخلايا الكبد لوحظ تراكم من الخلايا الالتهابية مع عدم ترتيب خلايا الكبد وفرط التهيج للخلايا المبطنـة للقنـوات المراريـة كمـا شـوهد تغيـرات فسادية للخلايـا المبطنـة للأنابيـب البوليـة فـي الكلـي وكانـت هـذه التغييرات شديدة في المجموعة الاولى اما المجموعة الثانية والثالثة فهي تقل أما المجموعة الرابعة فهي تكاد تشبه المجموعة الخامسة او المجموعة الضابطة. بعد العلاج بالطرق المخلتفة وجد ان العلاج بالشبة اقل تاثيرا من العلاج بكلوريد الحديدك اقل تأثيرا من العلاج بالبكتيريا.

(مجلة بنها للعلوم الطبية البيطرية: عدد 27(1):49-61, سبتمبر 2014)